# Mycobacterium avium-intracellulare Sinusitis

Shahin Nabi, MD, Osama A. Marglani, MD, FRCSC, and Amin R. Javer, MD, FRCSC, FARS

*ycobacterium avium-intracellulare* (MAI) sinusitis is rarely diagnosed. There are only nine previous cases documented in the literature,<sup>1–9</sup> most of which are in patients with acquired immune deficiency syndrome (AIDS). Awareness of MAI sinusitis may prove valuable to the practicing otolaryngologist, and an elevated index of suspicion is necessary in all immunocompromised patients with sinusitis, especially those refractory to medical management. Unless specific investigations for MAI are ordered, the diagnosis may be missed and complications may result.<sup>2,5</sup> We present the first case report of MAI sinusitis in a diabetic or organ transplant patient and the first in a non–HIV-infected immunocompromised adult. We also present a discussion of MAI and a literature review of MAI sinusitis.

## **Case Report**

A 40-year-old male with type 1 diabetes, on immunosuppressive treatment 10 years post-renal transplantation, presented in August 2005 with a 6-week history of leftsided nasal obstruction, left-sided facial pain, hyposmia, and a mild left-sided headache.

He had no previous history of sinus disease or nasal trauma. His past medical history included the diagnosis of type 1 diabetes at the age of 7 years and a cadeveric renal transplant in 1994 at the age of 29 years while on hemodialysis for chronic renal failure. Other complications of his diabetes included retinopathy, a toe amputation owing to gangrene, and hypertension from

#### DOI 10.2310/7070.2010.100018

© 2010 The Canadian Society of Otolaryngology-Head & Neck Surgery





his nephropathy. The patient was on multiple medications, including immunosuppressives (cyclosporine, prednisone, and mycophenolate mofetil) and insulin. The patient was human immunodeficiency virus (HIV) negative, and no other infectious diseases were identified.

His physical examination was remarkable for what was described as a papillomatous-like growth in his left nasal cavity, presenting on the septum and lateral nasal wall. The growth was biopsied, and the tissue sample was directly stained with auramine-O (fluorochrome technique) and showed 4+ acid-fast bacilli (AFB). The sample was subsequently smeared, after cultures grew, using the Kinyoun acid-fast stain and showed nontuberculous AFB; it was then probed for MAI. This isolate grew on both the Liquid-bioMérieux BacT/ ALERT (bioMérieux Industry, France) (bioMérieux Incorporated, Durham, NC) and solid culture Lowenstein-Jensen media specific for mycobacteria. DNA probes (Gen-Probe AccuProbe system; Gen-Probe Incorporated, San Diego, CA) confirmed the diagnosis of MAI. The patient was subsequently referred to Infectious Diseases in September 2005, where he was followed monthly and started on a triple-antibiotic regimen consisting of rifampin 300 mg once daily, azithromycin 625 mg once daily, and ethambutol 800 mg once daily.

His symptoms persisted with no improvement despite treatment with the standard triple-antibiotic regimen for 5 months. As a result, the patient was referred to the St. Paul's Hospital Sinus Centre. His physical examination was unremarkable except for a narrow left nasal cavity that was almost obstructed with the papillomatous-like growth. No pus, polyps, or other abnormalities were seen. A computed tomographic (CT) scan revealed complete opacification of his left frontal sinus, almost complete right and left maxillary sinus mucosal thickening, and a left-sided nasal spur (Figure 1).

Owing to his persistent symptoms of sinusitis refractory to medical management, image-guided functional endoscopic sinus surgery (FESS) was carried out together

Shahin Nabi: Department of Otolaryngology-Head and Neck Surgery, University of Western Ontario, London, ON; Osama A. Marglani and Amin R. Javer: Division of Otolaryngology, University of British Columbia, St. Paul's Hospital Sinus Centre, Vancouver, BC.

Poster presented at the 61st Canadian Society of Otolaryngology-Head and Neck Surgery Annual Meeting, Montreal, QC, May 14, 2007.

Address reprint requests to: Amin R. Javer, MD, FRCSC, FARS, St. Paul's Hospital, 1081 Burrard St, Vancouver, BC V6Z 1Y6; e-mail: sinussurgeon@drjaver.com

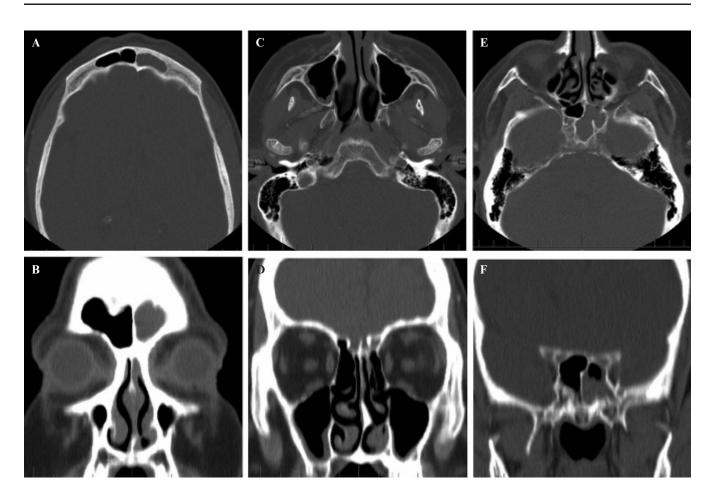

Figure 1. Preoperative computed tomographic scans showing complete opacification of the left frontal sinus (A, B), mucosal thickening of the maxillary sinuses (C, D), and significant opacification of the left sphenoid sinus (E, F).

with a nasal septal reconstruction. The left agger nasi cap was removed, and the frontal sinus was widely opened. The mucous membrane within the frontal sinus was thickened and fragile. Copious saline and antibiotic steroid solution lavage was carried out intraoperatively for the accessed sinuses. His triple-antibiotic therapy was continued postoperatively.

The patient showed an immediate improvement of his symptoms postoperatively. At 6 weeks postoperatively, he had no signs or symptoms of sinusitis. His sense of smell improved, and his nasal obstruction, headache, and facial pain were alleviated. On endoscopic examination, his nasal cavity and ethmoid, maxillary, and frontal sinuses appeared clear bilaterally, with no signs of infection. The patient's sinuses appeared well healed from his surgery. His triple-antibiotic therapy was discontinued at that point. Four months after surgery, a CT scan showed resolution of the left sphenoid opacification (Figure 2). At the 1-year follow-up, he continued to have no signs or symptoms of sinusitis, with healthy and clean-appearing sinuses on endoscopic nasal examination.

#### Discussion

MAI is an atypical or nontuberculous mycobacterium. There is some controversy in the literature regarding the nomenclature, but in the clinical and health care realm, it is generally accepted that MAI is synonymous with *Mycobacterium avium* complex (MAC), and both terms represent an infection by either *Mycobacterium intracellulare* or *Mycobacterium avium*.<sup>5,10–12</sup>

The present case report is the first to document MAI sinusitis in a diabetic or organ transplant patient and the first in a non–HIV-infected immunocompromised adult. A previous literature review exists on nontuberculous mycobacterium sinusitis.<sup>7</sup> Table 1 is an updated review of all previous cases of MAI sinusitis published in the English-language literature.<sup>1–7</sup> There are two other cases

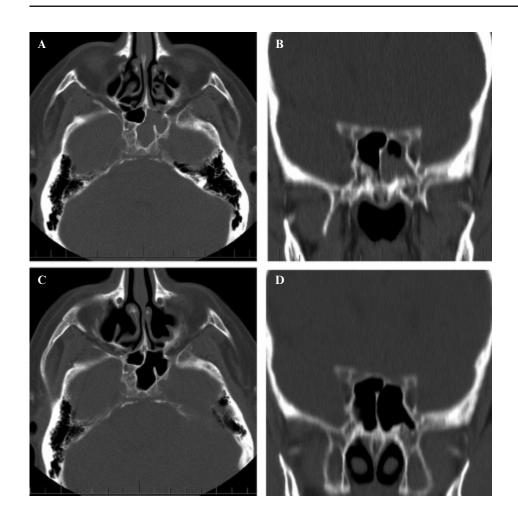



published in the international non–English-language literature, both in AIDS patients.<sup>8,9</sup> Other cases of non-MAI nontuberculous mycobacterial sinusitis have been reported involving *Mycobacterium chelonae*,<sup>13,14</sup> *Mycobacterium kansasii*,<sup>2,15,16</sup> and *Mycobacterium chelonaeabscessus* complex.<sup>7</sup>

MAI is omnipresent in the environment (soil, water, animals, dust, and dairy products).<sup>4,5,11,12,17–19</sup> Unlike *Mycobacterium tuberculosis*, human-to-human transmission is rare.<sup>4,5,11,12</sup> Inhalation, ingestion, and direct inoculation are thought to be the primary methods for MAI colonization of the respiratory and gastrointestinal tracts.<sup>4,5,11,12</sup> It is possible that the proximal location of the nasal cavity and paranasal sinuses in the aerodigestive tract in relation to the environment enables MAI to colonize these areas more easily.

Standard cultures often do not grow mycobacteria.<sup>5</sup> Mycobacteria-specific cultures should be obtained from the sinuses for definitive diagnosis<sup>5,17,20</sup>—AFB stains and histopathology alone are much less sensitive and specific than mycobacteria-specific cultures.<sup>4</sup> With sufficient

cultures, molecular testing techniques such as DNA probing can diagnose MAI within hours.<sup>5,17,20</sup>

MAI infections in immunocompromised individuals are not uncommon,<sup>12</sup> and its treatment in this population can be challenging. MAI is an opportunistic organism that is relatively more pathogenic than other environmental mycobacteria and very resistant to first-line antimycobacterial medications.<sup>21</sup> Treatment with multiple antibiotic agents allows rapid clearance of MAI from the bloodstream and decreases the danger of drug resistance.<sup>17,20</sup> Long-term antibiotic therapy with a macrolide (azithromycin or clarithromycin), in combination with companion drugs (ethambutol and rifampin), is an accepted protocol in the literature.<sup>5,17,20</sup> Nonetheless, surgical treatment of nontuberculous infections is often considered essential, as was the case in the present report.<sup>4,22–24</sup>

MAI has a predilection to disseminate in the immunocompromised host<sup>4,12</sup>—especially if left untreated. MAI infection is well documented as a recognized danger of renal transplant surgery.<sup>12</sup> It is the most common cause of disseminated bacterial infection in AIDS patients.<sup>5</sup> Of the

YothSindySindySindySindySindySindySindyDistributionDistribution199Naguib et al <sup>14</sup> NRNRNRNRNRNR1994Naguib et al <sup>14</sup> FontialNRNRNRNR1994Naguib et al <sup>14</sup> FontialNRNRNR1995Naguib et al <sup>14</sup> FontialNRNRNR1995Naguib et al <sup>14</sup> FontialNRNRNR1995Sussman <sup>3</sup> Bilateral maxillaryChildi, ageFPeriothal distancesNR1995Veise et al <sup>4</sup> Frontal, maxillaryDialChinkin and shiperiostealNRNR1995Veise et al <sup>4</sup> Frontal, maxillaryDialChinkin and shiperiostealNRPeriodical distancesNR1995Ferguson et al <sup>5</sup> Paninus disease38MPeriodical chinkin and shiperiostealNotPeriodical and sinuscy fialedDiat1997Ferguson et al <sup>5</sup> Paninus disease38MAcute pansinusitis and shipory of chonoic sinuscy fisical and sinuscyDiatConoseterial agents1997Ferguson et al <sup>6</sup> Paninus disease38NAcute pansinusitis and shipory of chonoic sinuscy fisical disease diseaseDiat1997Ferguson et al <sup>6</sup> Paninus disease18Acute pansinusitis and shipory of chonoic sinus surgery with postoperative disease2001997Ferguson et al <sup>6</sup> Bilateral sphenoid56FOthial cellulitis with crunt sinus <th></th> <th></th> <th></th> <th></th> <th></th> <th></th> <th></th> <th></th> <th></th>									
Zurlo et al <sup>1</sup> NR         NR         NR         Disseminated MAI         AIDS         NR           Naguib et al <sup>2*</sup> Frontal         33         M         Persistent acute frontal headaches         AIDS         Incision and drainage of and unitareal facial clema         ant unitareal facial clema         subgaleal abscess and subgroup of chronic thinosinustics         antimycobacterial agents           Sussman <sup>3</sup> Bilateral maxillary         Child, age         F         Fever of unknown origin and drainage of maxillary and history of chronic thinosinustics         AIDS         Drainage of maxillary and subperiositeal abscess and antimycobacterial agents           Sussman <sup>3</sup> Bilateral maxillary         13         F         Periothial cellulitis and subperiositeal Abscess and antimycobacterial agents           Sussman <sup>4</sup> Frontal, maxillary         13         F         Periothial cellulitis and subperiositeal None         enhoid sinuses; failed thistory of AIDS         Periodacterial agents           Weiss et al <sup>4</sup> Frontal, maxillary         13         F         Periothial cellulitis and subperiosteal None         endoscopic sinus           Weiss et al <sup>6</sup> Bilateral sphenoid         56         F         Orbital cellulitis with cranial nerve         None         Persion endoscopic sinus           Mra et al <sup>6</sup> Bilateral sphenoid         56         F	Year	Study	Sinus	Age (yr)	Sex	Presentation	Risk Factors	Definitive Management	Outcome
Naguib et alf*Frontal33MPersistent acute frontal headachesAIDSIncision and drainage of subgaleal abscess and ascondary to forontal sinus secondary to forontal sinus 	1992		NR	NR	NR	Disseminated MAI	AIDS	NR	NR
And untateral acta actema       and untateral acta actema       subgrade abscess and any ordenti sinus option and subgleal abscess and antimy-obscerial agents ostomytilis and subgleal abscess failed       and untateral abscess failed       subgrade abscess and antimy-obscerial agents ostomytilis and subgleal abscess failed         Sussman <sup>3</sup> Fartal maxillary, Land and subgleal abscess failed       AIDS       Pariange of maxillary and instroy of chonic thinosinusitis       AIDS       Drainage of maxillary and antimy-ostomytilis and subperiosteral agents and ethnoid       and ethnoid       antihotics and antimy-antihotics and antimy-obscerial agents and ethnoid       and ethnoid       antihotics and antimy-antihotics and antimy-antihotics and antimy-and ethnoid       antihotics and antimy-antihotics and antimy-antihotics and antimy-antihotics and antimy-activation         Ferguson et al <sup>5</sup> Fansinus disease       38       M       Acute pansinustits and history of       AIDS       Parainge of maxillary and         Mra et al <sup>6</sup> Bilateral maxillary, and       56       F       Orbital cellulitis with cranial nerve       antimycobacterial agents         Mra et al <sup>6</sup> Bilateral maxillary, and       56       F       Orbital cellulitis with cranial nerve       None       Operative sphenoid sinus	1994		Frontal	33	Μ	Persistent acute frontal headaches	AIDS	Incision and drainage of	Initial remission then relapse,
Susman <sup>3</sup> Bilateral maxillary       Child, age       F       econtary to notati status       antinycookcrtat agents         Sussman <sup>3</sup> Bilateral maxillary       NR       NR       AIDS       Drainage of maxillary and         NR       NR       Instory of chronic rhinosinusitis       AIDS       Drainage of maxillary and         Weiss et al <sup>4</sup> Frontal, maxillary,       13       F       Periorbital cellulitis and subperiosteal       Nne       chmoid sinuses; failed         Weiss et al <sup>4</sup> Frontal, maxillary,       13       F       Periorbital cellulitis and subperiosteal       Nne       chmoid sinuses; failed         Wreis et al <sup>6</sup> Fansinus disease       38       M       Acute parsinustits and history of       AIDS       Revision endoscopic sinus         Mra et al <sup>6</sup> Bilateral sphenoid       56       F       Orbital cellulitis with cranial nerve       Nne       Perainage; postoperative         Mra et al <sup>6</sup> Bilateral maxillary       8       Acute parsinustits and history of       Nne       Coperative sphenoid sinus         Mra et al <sup>6</sup> Bilateral maxillary       8       Corbital cellulitis with cranial nerve       Nne       Perainage; postoperative         Mra et al <sup>6</sup> Bilateral maxillary       8       Nne       Orbital cellulitis with cranial ne						and unilateral facial edema		subgaleal abscess and	death secondary to dis-
Sussman <sup>3</sup> Bilateral maxillary       Child, age       F       Fever of unknown origin and history of chronic rhinosinusitis       AIDS       Drainage of maxillary and ethmoid sinuses; failed antibiotics and antimy- cobacteria-specific agents         Weiss et al <sup>4</sup> Frontal, maxillary, and ethmoid       13       F       Periorhital cellulitis and subperiosteal       None       Periorbital cellulitis and secondary to frontoethmoid       ethmoid sinuses; failed antibiotics and antimy- secondary to frontoethmoid         Ferguson et al <sup>5</sup> Pansinus disease       38       M       Acute pansinusitis and history of secondary to frontoethmoid       AIDS       Periorbital gents antimycobacterial agents antimycobacterial agents         Mra et al <sup>6</sup> Bilateral sphenoid       56       F       Orbital cellulitis with cranial nerve involvement and cavernous sinus       None       Operative sphenoid sinus erropic sinus         Brown et al <sup>6</sup> Bilateral appenoid       56       F       Orbital cellulitis with cranial nerve thronbosis       None       Operative sphenoid sinus erropic sinus         Brown et al <sup>6</sup> Bilateral maxillary, ethmoid, and       8       M       Acute pansinustitis with cranial nerve thronbosis       None       Operative sphenoid sinus         Brown et al <sup>6</sup> Bilateral maxillary       8       M       Acute antihinosis with chronosis and headches       M       Acute pansinustitis with chrobosis and headches </td <td></td> <td></td> <td></td> <td></td> <td></td> <td>secondary to frontal sinus osteomyelitis and subgaleal abscess</td> <td></td> <td>апшпусовастепат аделия</td> <td>seminared ivlyl y ino later</td>						secondary to frontal sinus osteomyelitis and subgaleal abscess		апшпусовастепат аделия	seminared ivlyl y ino later
NRNRhistory of chronic rhinosinusitisethmoid sinuses; failed antibiotics and antimy- cobacteria-specific agentsWeiss et al <sup>4</sup> Frontal, maxillary, and ethmoid13FPeriorbital cellulitis and subperiostealNoneWeiss et al <sup>4</sup> Frontal, maxillary, and ethmoid13FPeriorbital cellulitis and subperiostealNoneFerguson et al <sup>5</sup> Pansinus disease38MAcute pansinusitisAcute pansinusitisAnooderial agentsMra et al <sup>6</sup> Bilateral sphenoid56FOrbital cellulitis with cranial nerveNoneAcute pansinusitisMra et al <sup>6</sup> Bilateral sphenoid56FOrbital cellulitis with cranial nerveNoneAcute pansinusitisBrown et al <sup>7</sup> Bilateral sphenoid56FOrbital cellulitis with cranial nerveNoneAcute pansinusitisBrown et al <sup>7</sup> Bilateral maxillary, ethmoid, and8MRecurrent thinosinusitis withCFAcotes parialBrown et al <sup>7</sup> Bilateral maxillary8MRecurrent thinosinusitis withCFBrosopic sinus surgery withBrown et al <sup>7</sup> Bilateral maxillary8MRecurrent thinosinusitis withCFBrosopic sinus surgery withBrown et al <sup>7</sup> Bilateral maxillary8MRecurrent thinosinusitis withCFBrosopic sinus surgery withBrown et al <sup>7</sup> Bilateral maxillary8MRecurrent thinosinusitis withCFBrosopic sinus surgery withBrown et al <sup>7</sup> Bilateral maxillary8M<	1995		Bilateral maxillary	Child, age	ц	Fever of unknown origin and	AIDS	Drainage of maxillary and	Death secondary to
Weiss et al <sup>4</sup> Frontal, maxillary, and ethmoid13FPeriorbital cellulitis and subperiosteal abscess (without osteomyelitis)antibiotics and antimy- cobacteria-specific agentsFerguson et al <sup>5</sup> Pansinus disease38MAcute pansinustisEndoscopic sinus surgery and abscess (without osteomyelitis)Ferguson et al <sup>5</sup> Pansinus disease38MAcute pansinustisantimycobacterial agents attimycobacterial agentsMra et al <sup>6</sup> Bilateral sphenoid56FOrbital cellulitis with cranial nerveNoneangery with postoperative triple antimycobacterialMra et al <sup>6</sup> Bilateral sphenoid56FOrbital cellulitis with cranial nerveNoneangertsBrown et al <sup>7</sup> Bilateral maxillary,8MRecurrent tand cavernous sinus involvement and cavernous sinus sinuolytic sinus involvement and cavernous sinus sinuolytic sinus involvement and cavernous sinus sinuolytic sinus gentsBrown et al <sup>7</sup> Bilateral maxillary,Brown et al <sup>7</sup> Bilateral maxillary,8MRecurrent thinosinusitis with polyposis and headachesCFPeriorbitic sinus secusticBrown et al <sup>7</sup> Bilateral maxillary,8MRecurrent thinosinus tis with polyposis and headachesCFPeriorbitic sinus secustic				NR		history of chronic rhinosinusitis		ethmoid sinuses; failed	disseminated MAI 6 mo
Weiss et al^4Frontal, maxillary, and ethmoid13FPeriorbital cellulitis and subperiosteal abscess (without osteomyclitis)cobacteria-specific agents external frontal sinus trephi- secondary to frontoethmoidFeguson et al^5Pansinus disease38MAcute pansinustis and history of sinusitisAIDSRevision endoscopic sinus surgery and external frontal sinus trephi- antimycobacterial agents disseminated MAIFreguson et al^5Pansinus disease38MAcute pansinusitis and history of disseminated MAIAIDSRevision endoscopic sinus surgery with postoperative triple antimycobacterial agents involvement and cavernous sinusMra et al^6Bilateral sphenoid56FOrbital cellulitis with cranial nerveNoneOperative sphenoid sinus erriple antimycobacterial, agentsBrown et al^7Bilateral maxillary, ethmoid, and8MRecurrent thinosinus tits with cateralsCFEndoscopic sinus surgery with polyposis and headachesBrown et al7Bilateral maxillary, ethmoid, and8MRecurrent thinosinus tits with cateralsCFEndoscopic sinus surgery with polyposis and headaches								antibiotics and antimy-	after presentation
Weise et $al^4$ Frontal, maxillary,13FPeriorbital cellulitis and subperiostealNoneEndoscopic sinus surgery and external frontal sinus trephi- nation with postoperative secondary to frontoethmoidEndoscopic sinus surgery and external frontal sinus trephi- nation with postoperative antimycobacterial agents antimycobacterial agents disseminated MAIEndoscopic sinus surgery and external frontal sinus trephi- nation with postoperative antimycobacterial agents antimycobacterial agents antimycobacterial agents antimycobacterial agents antimycobacterial agents antimycobacterial agents agentsMra et al6Bilateral sphenoid56FOrbital cellulitis with cranial nerve involvement and cavernous sinusNoneBrown et al7Bilateral maxillary, a8MRecurrent thinosi agentsAntoBrown et al7Bilateral maxillary, ethmoid, and ethmoid, and8MRecurrent thinosinusitis with cranial nerve agentsNoneBrown et al7Bilateral maxillary, a8MRecurrent thinosinusitis with cardial specific agents, and warfarin sphenoidTPeriorbitis with cranial nerve agentsAntosoperative agentsBrown et al7Bilateral maxillary8MRecurrent thinosinusitis with cranial nerve agentsTPeriorbitis agentsBrown et al7Bilateral maxillary8MRecurrent thinosinusitis with polyposis and headchesTPeriorbitis agentsPeriorbitis agentsBrown et al7Bilateral maxillary8MRecurrent thinosinusitis with polyposis and headches <t< td=""><td></td><td></td><td></td><td></td><td></td><td></td><td></td><td>cobacteria-specific agents</td><td></td></t<>								cobacteria-specific agents	
and ethmoidabscess (without osteomyelitis)external frontal sinus trephi- nation with postoperative secondary to frontoethmoidexternal frontal sinus trephi- nation with postoperative antimycobacterial agents disseminated MAIexternal frontal sinus trephi- nation with postoperative antimycobacterial agents surgery with postoperative involvement and cavernous sinusFerguson et al5Pansinus disease38MAcute pansinusitis and history of disseminated MAIAIDSRevision endoscopic sinus surgery with postoperative triple antimycobacterial agentsMra et al6Bilateral sphenoid56FOrbital cellulitis with cranial nerveNoneOperative sphenoid sinus triple antimycobacterial agentsBrown et al7Bilateral maxillary,8MRevision endoscopic sinus surgery with postoperative thrombosisBrown et al7Bilateral maxillary,8MRecurrent thronosinus antimycobacterialsBrown et al7Bilateral maxillary,8MRecurrent thronosinus antimycobacterialsBrown et al7Bilateral maxillary,8MRecurrent thronosinus sinus antimycobacterialsBrown et al7Bilateral maxillary,8MRecurrent thronosinus sinus antimycobacterials <tr< td=""><td>1997</td><td>Weiss et al<sup>4</sup></td><td>Frontal, maxillary,</td><td>13</td><td>ц</td><td>Periorbital cellulitis and subperiosteal</td><td>None</td><td>Endoscopic sinus surgery and</td><td>Resolved at 5 mo</td></tr<>	1997	Weiss et al <sup>4</sup>	Frontal, maxillary,	13	ц	Periorbital cellulitis and subperiosteal	None	Endoscopic sinus surgery and	Resolved at 5 mo
Ferguson et al5Pansinus disease38Maccondary to frontoethmoidnation with postoperative antimycobacterial agents insertisFerguson et al6Pansinus disease38MAcute pansinusitis and history ofAIDSRevision endoscopic sinus autimycobacterial agents insertieMra et al6Bilateral sphenoid56FOrbital cellulitis with cranial nerveNoneNoneMra et al6Bilateral sphenoid56FOrbital cellulitis with cranial nerveNoneOperative sphenoid sinus agentsBrown et al7Bilateral maxillary,8MRecurrent thinosinusitis withCFEndoscopic sinus agents, and warfarin antipotosertial antibotosisBrown et al7Bilateral maxillary,8MRecurrent thinosinusitis withCFEndoscopic sinus surgery with polyposis and headachesSphenoidsphenoidS1Polyposis and headachesS1S1S2S2			and ethmoid			abscess (without osteomyelitis)		external frontal sinus trephi-	postoperatively
Ferguson et al5Pansinus disease38Msinusitisantimycobacterial agentsRevision et al6Pansinus disease38MAcute pansinusitis and history ofAIDSRevision endoscopic sinusMra et al6Bilateral sphenoid56FOrbital cellulitis with cranial nerveNonePansinusMra et al6Bilateral sphenoid56FOrbital cellulitis with cranial nerveNoneParainage; postoperativeMra et al6Bilateral sphenoid56FOrbital cellulitis with cranial nerveNonePansinusBrown et al7Bilateral maxillary,8MRecurrent thinosinusitis withCFPadoscopic sinus surgery withBrown et al7Bilateral maxillary,8MRecurrent thinosinusitis withCFEndoscopic sinus surgery withBrown et al7ethmoid, andpolyposis and headachesCFPadoscopic sinus surgery with						secondary to frontoethmoid		nation with postoperative	
Ferguson et al5Pansinus disease38MAcute pansinusitis and history ofAIDSRevision endoscopic sinus surgery with postoperativeMra et al6Bilateral sphenoid56FOrbital cellulitis with cranial nerveNoneagentsMra et al6Bilateral sphenoid56FOrbital cellulitis with cranial nerveNoneagentsMra et al6Bilateral sphenoid56FOrbital cellulitis with cranial nerveNoneagentsMra et al6Bilateral sphenoid56FOrbital cellulitis with cranial nerveNoneagentsBrown et al7Bilateral maxillary, at8MRecurrent thinosinus tits withCFEndoscopic sinus surgery withBrown et al7Bilateral maxillary, achoid8MRecurrent thinosinus tits withCFEndoscopic sinus surgery withBrown et al7Bilateral maxillary, achoid8MRecurrent thinosinus tits withCFEndoscopic sinus surgery withBrown et al7Bilateral maxillary, achoid8MRecurrent thinosinus tits withCFEndoscopic sinus surgery with						sinusitis		antimycobacterial agents	
$\label{eq:main set al} \mbox{Mra et al}^6 \mbox{Bilateral sphenoid} 56 \mbox{F} \mbox{Orbital cellulitis with cranial nerve} None triple antimycobacterial agents involvement and cavernous sinus thrombosis thrombosis thrombosis antipacterials, antipacterials, antimycobacterials, antimycobacterials, antimycobacterials, antimycobacterials, antimycobacterials, antimoted, and polyposis and headaches headaches postoperative antipotic sinus surgery with polyposis and headaches postoperative antipotic sinus surgery with postoperative antipotic sinus surgery with polyposis and headaches postoperative antipotic sinus surgery with postoperative antibitotic sinus surgery with postoperative antipotic sinus surgery with postoperative antipotic sinus surgery with sphenoid sphenoid sinus antipotic sinus surgery with sphenoid sphenoid sinus surgery sinus surgery with sphenoid sphenoid sinus surgery sphenoid sp$	1997	Ferguson et al <sup>5</sup>	Pansinus disease	38	Μ	Acute pansinusitis and history of	AIDS	Revision endoscopic sinus	Death secondary to AIDS and
$\label{eq:Mra} \mbox{Rra} et al^6 \\ \mbox{In et al}^6 \\ \mbox{In et al}^7 \\ In$						disseminated MAI		surgery with postoperative	disseminated MAI infection
$ \begin{array}{llllllllllllllllllllllllllllllllllll$								triple antimycobacterial	2 mo postoperatively
Mra et al <sup>6</sup> Bilateral sphenoid 56 F Orbital cellulitis with cranial nerve None Operative sphenoid sinus involvement and cavernous sinus drainage; postoperative thrombosis antibacterials, antibacterials, antimycobacteria-specific agents, and warfarin ethmoid, and polyposis and headaches postoperative antibiotics								agents	
Brown et al <sup>7</sup> Bilateral maxillary, 8       M       Recurrent rhinosinus involvement and cavernous sinus drainage; postoperative thrombosis         Brown et al <sup>7</sup> Bilateral maxillary, 8       M       Recurrent rhinosinusitis with CF       Endoscopic sinus surgery with C         ethmoid, and       polyposis and headaches       postoperative antibiotics	2002	Mra et al <sup>6</sup>	Bilateral sphenoid	56	ц	Orbital cellulitis with cranial nerve		Operative sphenoid sinus	Gradual partial recovery of eye
Brown et al <sup>7</sup> Bilateral maxillary, 8       M       Recurrent rhinosinusitis with CF       Endoscopic sinus surgery with sphenoid         ethmoid, and       polyposis and headaches       postoperative antibiotics						involvement and cavernous sinus		drainage; postoperative	at 1 yr postoperatively
Brown et al <sup>7</sup> Bilateral maxillary, 8 M Recurrent rhinosinusitis with CF Endoscopic sinus surgery with ethmoid, and polyposis and headaches postoperative antibiotics sphenoid						thrombosis		antibacterials,	
Brown et al <sup>7</sup> Bilateral maxillary, 8 M Recurrent rhinosinusitis with CF Endoscopic sinus surgery with ethmoid, and polyposis and headaches postoperative antibiotics sphenoid								antimycobacteria-specific	
Brown et al <sup>7</sup> Bilateral maxillary, 8 M Recurrent rhinosinusitis with CF Endoscopic sinus surgery with ethmoid, and polyposis and headaches postoperative antibiotics sphenoid		I						agents, and warfarin	
and postoperative antibiotics	2007	Brown et $al^7$	Bilateral maxillary,		Μ	Recurrent rhinosinusitis with	CF	Endoscopic sinus surgery with	Clinically well at 1 mo
sphenoid			ethmoid, and			polyposis and headaches		postoperative antibiotics	postoperatively
			sphenoid						

 Table 1. Previous Cases of Mycobacterium avium-intracellulare Sinusitis

E54

AIDS = acquired immune deficiency syndrome; CF = cystic fibrosis; MAI = *Mycobacterium avium-intracellulare*; NR = not reported. \*MAI and *Mycobacterium kansasii* coinfection.

many known diseases that MAI can cause in immunocompromised hosts, standard medical textbooks seldom mention MAI sinusitis.<sup>3,12</sup> MAI infection in the sinuses can serve as a nidus for disseminated disease.<sup>2–5,11</sup> MAI disseminates via the heterogeneous route and has a predilection to spread to many sites, including the bone marrow, spleen, and liver.<sup>2–5,11</sup>

# Conclusion

The present case report is the first to document MAI sinusitis in a non-HIV-infected immunocompromised adult. It is also the first case report of MAI sinusitis documented in a diabetic or organ transplant patient. Nontuberculous mycobacterial sinusitis should be considered in all immunocompromised patients presenting with signs and symptoms of sinusitis, especially those refractory to standard medical treatment.<sup>2,5</sup> Routine cultures do not grow mycobacteria; thus, mycobacteria-specific cultures should be obtained from the sinuses in combination with molecular techniques such as DNA probing.<sup>5,17,20</sup> AFB stains and histopathology alone are much less sensitive and specific.<sup>5,17,20</sup> MAI infection of the sinuses can serve as a nidus for disseminated disease. A delay in diagnosis can result in high mortality owing to an increased likelihood of dissemination to vital organs in untreated immunocompromised patients. Meticulous FESS in conjunction with antimycobacterial triple medical therapy appears to be an effective and safe treatment option.

### Acknowledgement

Financial disclosure of authors and reviewers: None reported.

#### References

- 1. Zurlo JJ, Feuerstein IM, Lebovics R, et al. Sinusitis in HIV-1 infection. Am J Med 1992;93:157–62.
- Naguib MT, Byers JM, Slater LN. Paranasal sinus infection due to atypical mycobacteria in two patients with AIDS. Clin Infect Dis 1994;19:789–91.
- Sussman SJ. Sinusitis caused by Mycobacterium avium-intracellulare in a patient with human immunodeficiency virus. Pediatr Infect Dis J 1995;14:726–7.
- Weiss RL, Zahtz GD, Isenberg H. Nontuberculous mycobacterial infection of the frontal sinus in a child. Otolaryngol Head Neck Surg 1997;116:110–2.

- Ferguson BJ, Kapadia SB, Carrau RL. Mycobacterium avium complex infection of the paranasal sinuses. Otolaryngol Head Neck Surg 1997;117(6):S160–2.
- Mra Z, Roach J, Brook A. Infectious and neoplastic disease of the sphenoid. Rhinology 2002;40:34–40.
- Brown SM, DeCelie-Germana JK, Shikowitz MJ, et al. Nontuberculous mycobacterial sinusitis in children with cystic fibrosis. Int J Pediatr Otorhinolaryngol Extra 2007;2:9–13.
- Cibrian F, Quiles I, Anaut P, et al. Sinusitis caused by Mycobacterium avium-M. intracellulare in a patient with HIV infection. Enferm Infecc Microbiol Clin 1996;14:401–2.
- 9. Tsi L, Galvez A, Broto J, et al. Sinusitis in HIV infection. Acta Otorrinolaringol Esp 1994;45:301–2.
- 10. Turenne CY, Wallace R, Behr MA. Mycobacterium avium in the postgenomic era. Clin Microbiol Rev 2007;20:205–29.
- An official ATS/IDSA statement: diagnosis, treatment, and prevention of nontuberculous mycobacterial diseases. Am J Respir Crit Care Med 2007;175:367–416.
- 12. Grange JM. Mycobacteria and human disease. 2nd ed. London: Arnold; 1996.
- Spring PM, Miller RH. Initial report of primary sinusitis caused by an atypical pathogen (Mycobacterium chelonae) in an immunocompetent adult. Ear Nose Throat J 1999;78:358–9, 362–4.
- 14. Eron LJ, Huckins C, Park CH, et al. Mycobacterium chelonei infects the maxillary sinus. Va Med 1981;108:335–8.
- Li CX, Szuba MJ, Schuman P, et al. Mycobacterium kansasii sinusitis in a patient with AIDS. Clin Infect Dis 1994;19: 792–3.
- Upadhyay S, Marks SC, Arden RL, et al. Bacteriology of sinusitis in human immunodeficiency virus-positive patients: implications for management. Laryngoscope 1995;105:1058–60.
- Wagner D, Young LS. Nontuberculous mycobacterial infections: a clinical review. Infection 2004;32:257–70.
- Falkinham JO. Nontuberculous mycobacteria in the environment. Clin Chest Med 2002;23:529–51.
- Horsburgh CR. Epidemiology of Mycobacterium avium complex. In: Korvick JA, Benson CA, editors. Mycobacterium avium– complex infection: progress in research and treatment, Lung biology in health and disease. Vol 87. New York: Marcel Dekker; 1996. p. 1–22.
- Katoch VM. Infections due to non-tuberculous mycobacteria (NTM). Indian J Med Res 2004;120:290–304.
- Horsburgh CR. Mycobacterium avium complex infection in the acquired immunodeficiency syndrome. N Engl J Med 1991;324: 1332–8.
- 22. Wolinsky E. Nontuberculous mycobacteria and associated diseases. Am Rev Respir Dis 1979;119:107–59.
- Olsen NR. Nontubercutous mycobacterial infections of the face and neck, practical considerations. Laryngoscope 1981;91:1714– 26.
- 24. Schaad UB, Votteter TR, McCracken GH, et al. Management of atypical mycobacterial lymphadenitis in childhood: a review based on 380 cases. J Pediatr 1979;95:356–60.

Copyright of Journal of Otolaryngology -- Head & Neck Surgery is the property of B.C. Decker Inc. and its content may not be copied or emailed to multiple sites or posted to a listserv without the copyright holder's express written permission. However, users may print, download, or email articles for individual use.